

716 13

← 22 20 24

FIG. 1B

FIG. 2

_____ 30

FIG. 3

Case	Age	Sex	Duration	Location	Findings
1	10	M	10 days	Left lower leg	Small, well-circumscribed, raised, erythematous papule with a central vesicle.
2	12	F	15 days	Right upper arm	Large, irregular, raised, erythematous plaque with a central vesicle.
3	15	M	20 days	Left lower leg	Small, well-circumscribed, raised, erythematous papule with a central vesicle.
4	18	F	25 days	Right upper arm	Large, irregular, raised, erythematous plaque with a central vesicle.
5	20	M	30 days	Left lower leg	Small, well-circumscribed, raised, erythematous papule with a central vesicle.
6	22	F	35 days	Right upper arm	Large, irregular, raised, erythematous plaque with a central vesicle.
7	25	M	40 days	Left lower leg	Small, well-circumscribed, raised, erythematous papule with a central vesicle.
8	28	F	45 days	Right upper arm	Large, irregular, raised, erythematous plaque with a central vesicle.
9	30	M	50 days	Left lower leg	Small, well-circumscribed, raised, erythematous papule with a central vesicle.
10	32	F	55 days	Right upper arm	Large, irregular, raised, erythematous plaque with a central vesicle.
11	35	M	60 days	Left lower leg	Small, well-circumscribed, raised, erythematous papule with a central vesicle.
12	38	F	65 days	Right upper arm	Large, irregular, raised, erythematous plaque with a central vesicle.
13	40	M	70 days	Left lower leg	Small, well-circumscribed, raised, erythematous papule with a central vesicle.
14	42	F	75 days	Right upper arm	Large, irregular, raised, erythematous plaque with a central vesicle.
15	45	M	80 days	Left lower leg	Small, well-circumscribed, raised, erythematous papule with a central vesicle.
16	48	F	85 days	Right upper arm	Large, irregular, raised, erythematous plaque with a central vesicle.
17	50	M	90 days	Left lower leg	Small, well-circumscribed, raised, erythematous papule with a central vesicle.
18	52	F	95 days	Right upper arm	Large, irregular, raised, erythematous plaque with a central vesicle.
19	55	M	100 days	Left lower leg	Small, well-circumscribed, raised, erythematous papule with a central vesicle.
20	58	F	105 days	Right upper arm	Large, irregular, raised, erythematous plaque with a central vesicle.

000000-09582560

FIG 4A

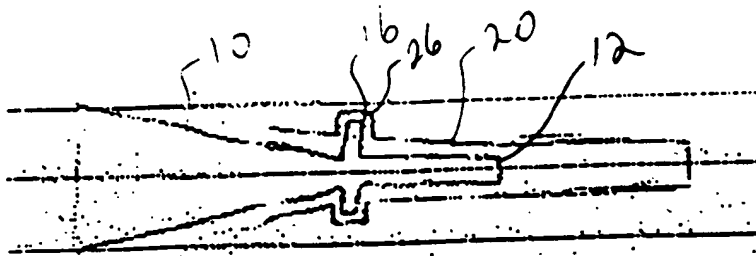

FIG 4B

FIG 4C

FIG 4D

FIG 4E



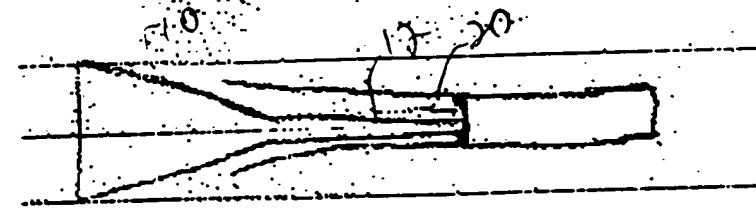

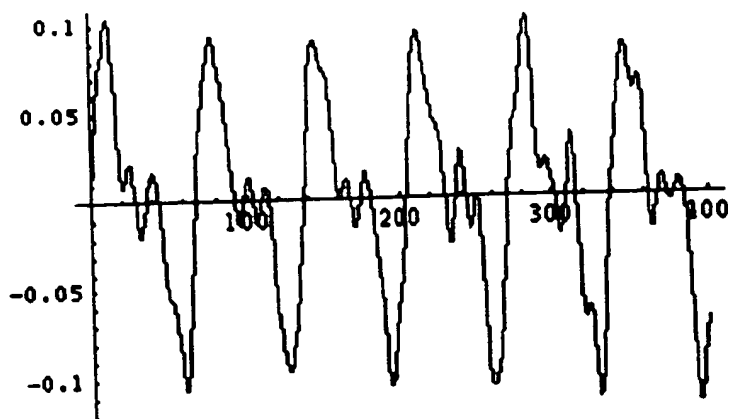

FIG. 5A

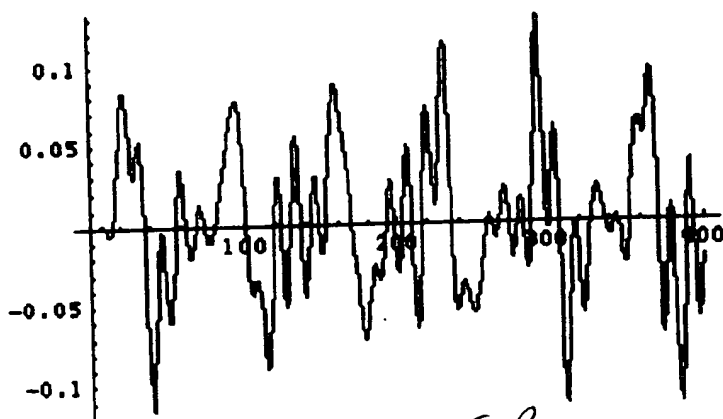

FIG. 5B

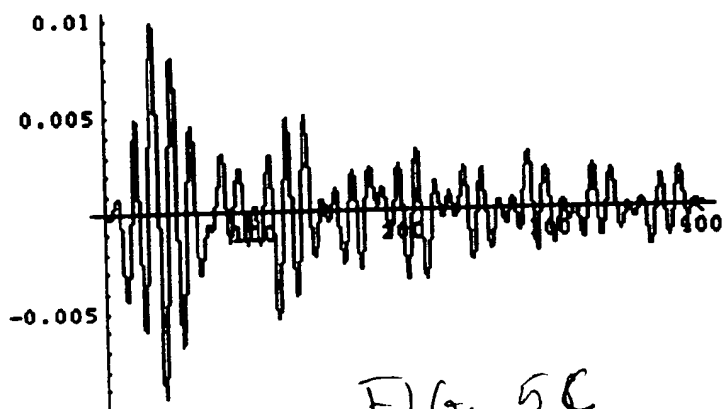

FIG. 5C

00020-09582560



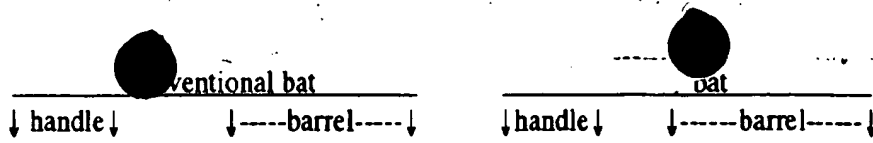

FIG. 6A



FIG. 6B



FIG. 6C



FIG. 6D

FIG. 6E

FIG. 6F



FIG. 6G

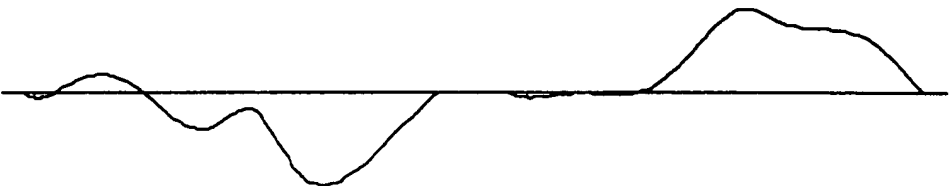

FIG. 6H



FIG. 6I



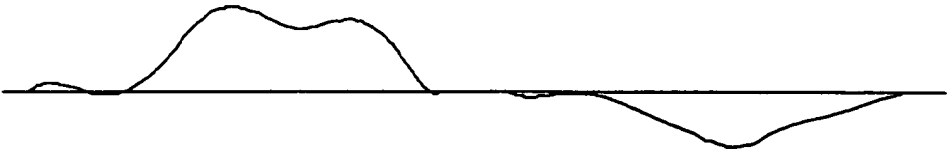

FIG. 6J



000000-09582560

000220 09582560

Seconds 0.01 0.02 0.03 0.04 0.05 0.06 0.07 0.08 0.09

FIG. 7A

BEST AVAILABLE COPY

00020 09582560

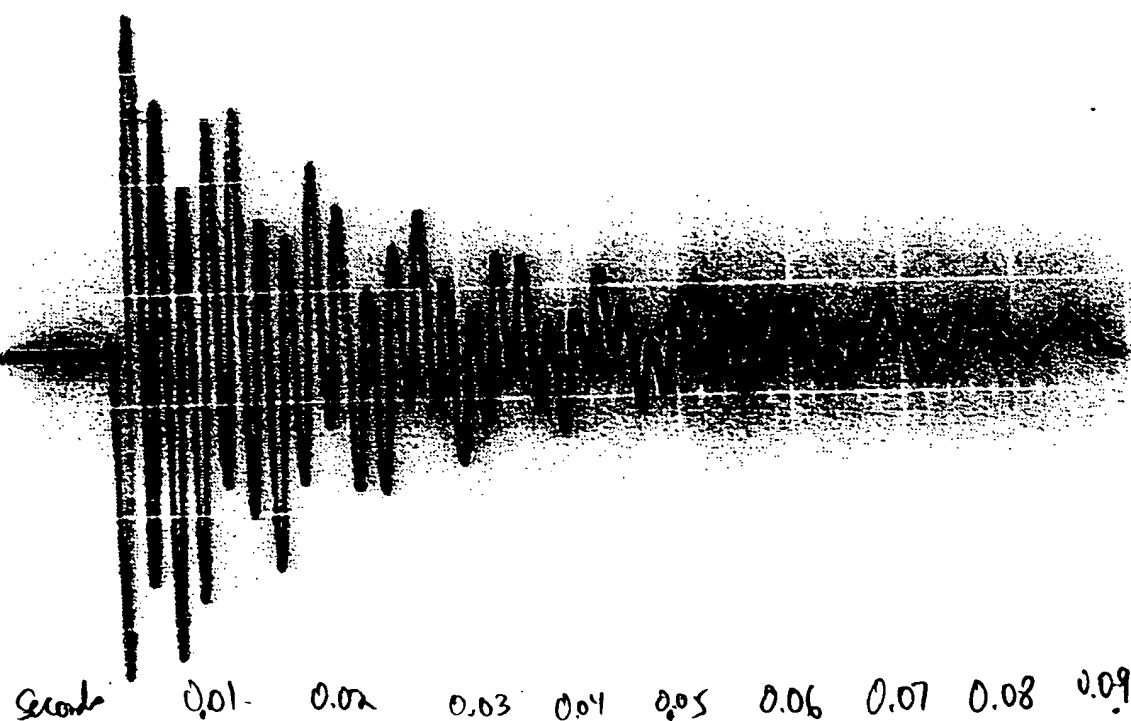

FIG. 7B

BEST AVAILABLE COPY

00020-09582560

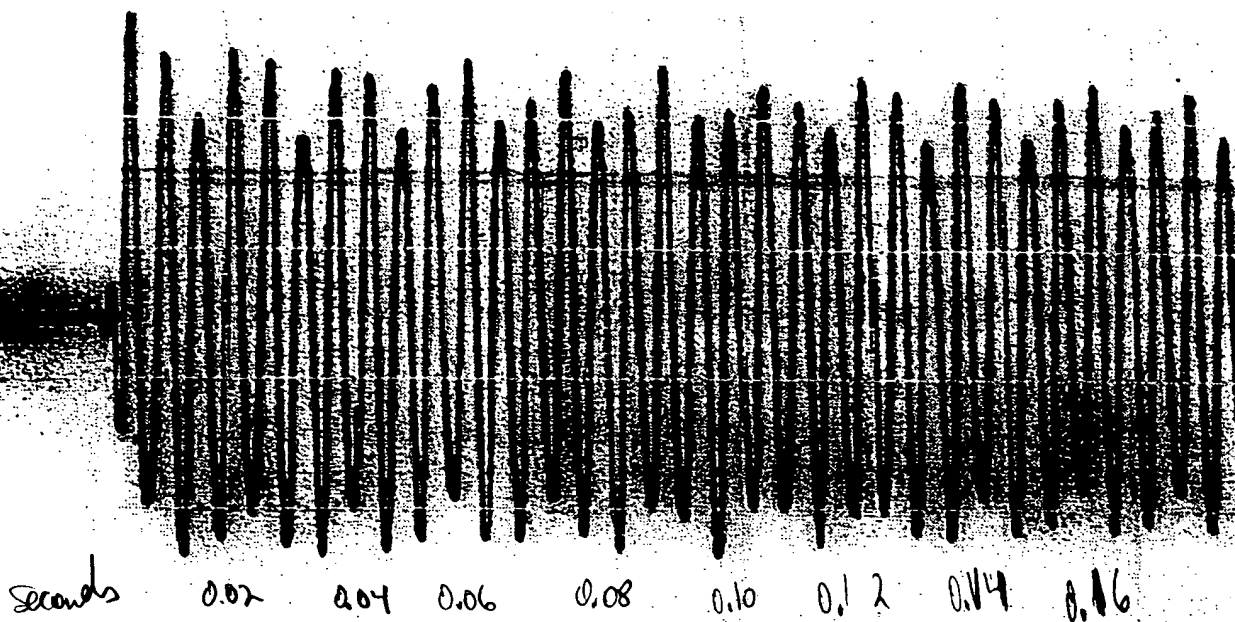

FIG. 8A

00528560-032000

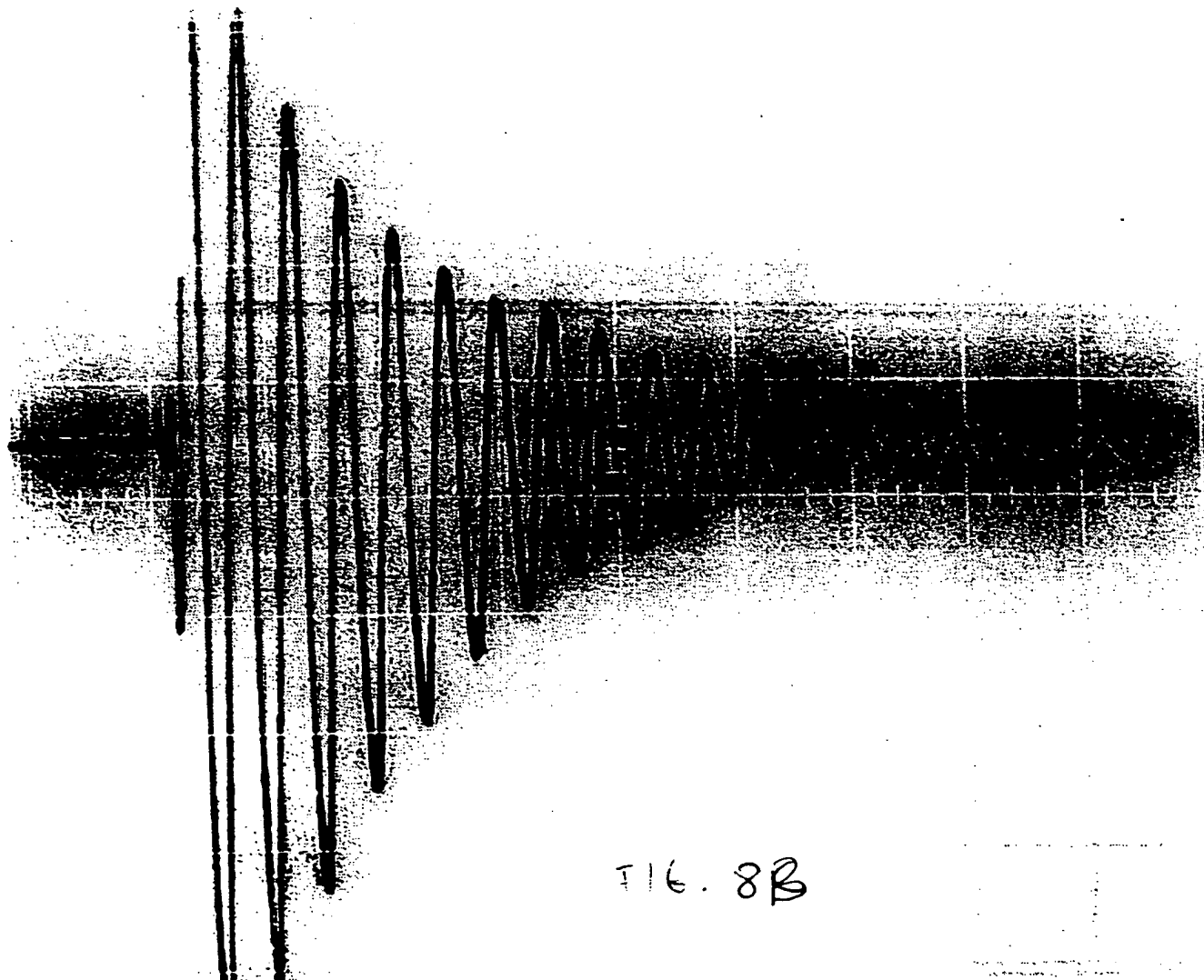

Fig. 8B

0.02 0.04 0.06 0.08 0.10 0.12 0.14 0.16

BEST AVAILABLE COPY

000250-09582560



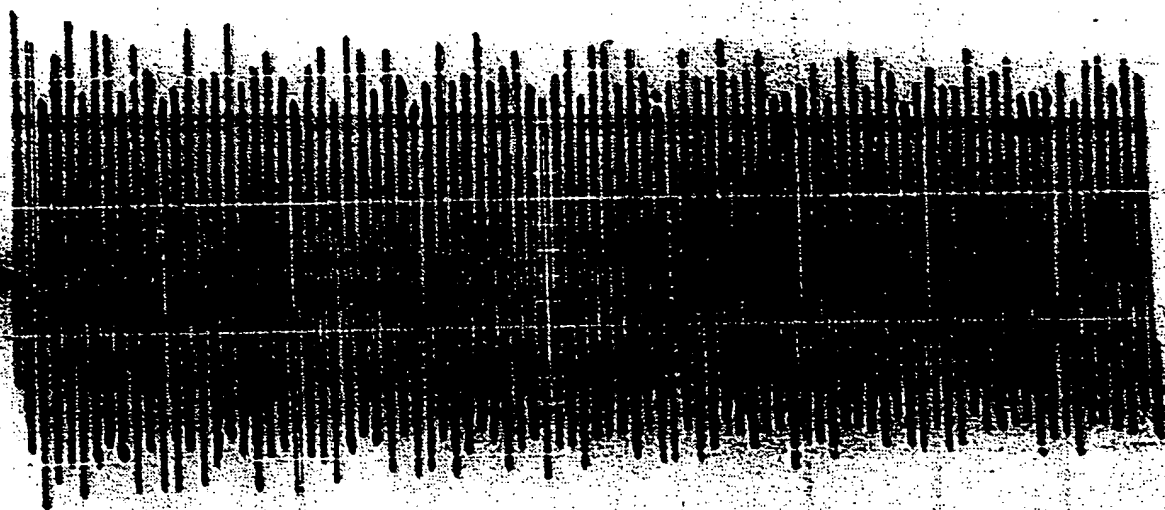

0.05 0.10 0.15 0.2 0.25 0.30 0.35 0.40

FIG. 8C

BEST AVAILABLE COPY

